Non ∆F 508 Cystic Fibrosis Diagnosed at Age 50 in an African American Male: A Primary Care Perspective

Anthony Otekeiwebia^{*}, Adesorji Oderinde, Chinedu Ivonye

Morehouse School of medicine, Atlanta, Georgia, United States

Abstract We present a case of a 50 year old African American male who presented with a productive cough and found to have bronchiectatic changes on his imaging studies, a sweat test was positive and subsequently a genetic analysis was done which showed a 711 mutation with deletion in intron 5. Identification of patients with atypical cystic fibrosis is of particular importance to the primary care physicians because appropriate referral and treatment can substantially affect quality of life and life expectancy.

Keywords Atypical cystic fibrosis, Adult, African Americans

Cystic fibrosis is a multisystem disease characterized by chronic pulmonary infection and bronchiectasis, pancreatic exocrine impairment, and elevated sweat chloride. With advances in and availability of screening tools, increasing number of cases of cystic fibrosis is diagnosed in adulthood. These patients are characterized by high variability in the presentation and severity, in association with identification of a growing number of mild cases. As it is estimated that within the next decade more than half of all individuals with cystic fibrosis (CF) will be aged 18 years or older, primary caregivers are more likely to come across patients with cystic fibrosis [1]. Identification of patients with atypical CF is of particular importance to the primary care physicians because appropriate referral and treatment can substantially affect quality of life and life expectancy [2]. In addition, identification and counseling of family members about this common recessive disorder is important for additional case detection and reproductive planning [2].

1. Case Presentation

Our patient first presented at age 57 with chronic productive cough, shortness of breath, fever, weight loss and occasional wheezing. He is a non-smoker and has a daughter. His family history is unremarkable except for coronary artery disease in his brother and father, diabetes mellitus with peripheral vascular disease in his father and diabetes mellitus in his mother. His medical history is significant for latent tuberculosis infection which was treated with isoniazid and recurrent admissions for pneumonias. Seven years

Published online at http://journal.sapub.org/cp

previously, he was seen by a Pulmonologist at Detroit medical center, Michigan for recurrent productive cough, which was associated with weight loss and shortness of breath. His physical examination was significant for digital clubbing, prolonged expiratory phase and a wide spread rhonchi.

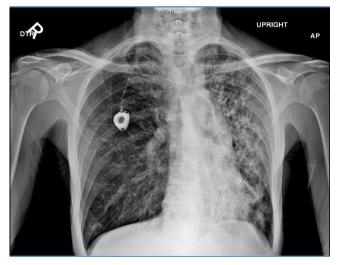

Figure 1. Chest X ray showing bilateral diffuse reticulonodular opacities and central bronchiectasis

A chest X ray [fig 1] revealed a bilateral diffuse reticulonodular opacities with Hyperinflation and central bronchiectasis and his respiratory culture was positive for Staphylococcus aureus and pseudomonas aeruginosa. Patient was appropriately treated and on follow up, his pulmonary function test showed hyperinflation with substantial airway obstruction, normal diffusion capacity, and no change in obstruction following bronchodilator use. A chest computed tomography scan [fig 2] showed pulmonary hyperexpansion with bronchiectatic changes, interstitial thickening and

^{*} Corresponding author:

tonyoteks@yahoo.com (Anthony Otekeiwebia)

Copyright © 2015 Scientific & Academic Publishing. All Rights Reserved

fibrosis. Subsequently a bone Densitometry revealed osteoporosis of the lumbar spine and an Allergic Bronchogenic Pulmonary Aspergillosis (ABPA) Panel was also positive. The patient underwent a sweat chloride testing which was positive and a subsequent genetic analysis showed 711 mutation with deletion in intron 5, both of which were diagnostic of cystic fibrosis.

This patient has atypical cystic fibrosis with pancreatic sufficiency and his disease course has been complicated by poor adherence to medication, including respiratory treatments and airway clearance. His sputum is chronically infected with pseudomonas aeruginosa, Alcaligenes xylosoxidans (highly resistant with variable antibiotic susceptibilities), and Methicillin-resistant Staphylococcus aureus and his pulmonary function test [fig 3] has remarkably deteriorated with the recurrent pneumonias over the last 7 years post diagnosis.

2. Discussion

This patient's diagnosis of cystic fibrosis was unique. He presented with chronic productive cough, his chest imaging showed centralbronchiectasis and hisinitial studies respiratory culture yielded Pseudomonas aeruginosa and staphylococcus aureus. Subsequent evaluation was significant for a positive ABPA panel and at this point his diagnostic work up could have stopped given the known causal relationship between ABPA and bronchiectasis [3]. However, the presence of osteoporotic changes on his initial imaging studies with bronchiectasis and cystic fibrosis associated pathogen prompted further search. Cystic fibrosis (CF) is a multisystem disease affecting the digestive system, sweat glands, upper and lower respiratory tracts, and the reproductive tract, but progressive lung disease continues to be the major cause of morbidity and mortality [4, 5]. CF is

characterized by abnormal transport of chloride and sodium across the respiratory epithelium, resulting in thickened, viscous airway secretions [5, 6]. Over a highly variable time course ranging from months to decades after birth, individuals eventually develop chronic infection of the respiratory tract with a characteristic array of bacterial flora [5, 7], leading to progressive respiratory insufficiency and eventual respiratory failure. The diagnosis of cystic fibrosis requires the presence of cystic fibrosis phenotype and laboratory evidence of Cystic fibrosis transmembrane conductance regulator (CFTR) dysfunction. These include (1) chronic sinopulmonary disease as manifested by chronic cough and sputum production, persistent infection with typical cystic fibrosis pathogens including Staphylococcus aureus, Haemophilusinfluenzae, Pseudomonas aeruginosa, and Burkholderia cepacia, radiographic evidence of bronchiectasis, and chronic sinusitis, often with nasal polyposis; (2) gastrointestinal tract and nutritional abnormalities as manifested by pancreatic insufficiency or recurrent pancreatitis, meconium ileus or distal intestinal obstruction syndrome, failure to thrive or chronic malnutrition, and evidence of focal biliary cirrhosis; and (3) male urogenital problems as manifested by congenital bilateral absence of the vas deferens and obstructive azoospermia [1]. Individuals who demonstrate 1 or more of these features fulfill the criteria for a cystic fibrosis phenotype. But because many of these features are not specific, it is essential that laboratory evidence of CFTR dysfunction is also established before making a diagnosis of cystic fibrosis. Dysfunction in CFTR will have to be demonstrated by a sweat chloride level greater than 60 mEq/L, CFTR genotyping showing the presence of 2 known cystic fibrosis mutations or characteristic bioelectric abnormalities by direct measurement of CFTR function in nasal epithelium [1].

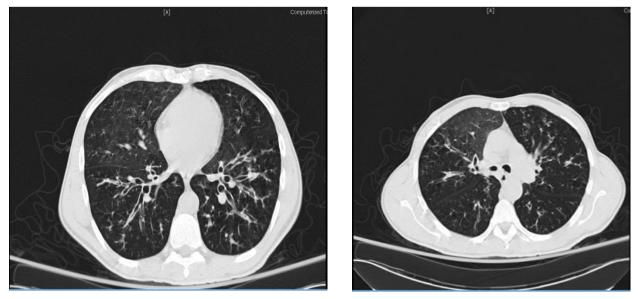

Figure 2. CT scan showing bronchiectasis, interstitial thickness and fibrosis

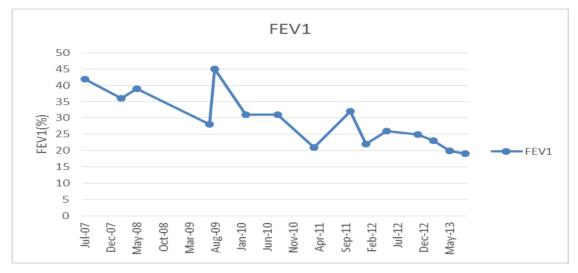

Figure 3. Forced expiratory volume in the first second (FEV1) from 2007 to 2013

Table 1.	Etiological factor factors associated with bronchiectasis	

Etiology	Associated clinical conditions	
Infectious disease	Tuberculosis, non-tuberculous mycobacteria, adenovirus, recurrent pneumonia and pertussis	
Acquired bronchial obstruction	Tumor, foreign body, chronic obstructive pulmonary disease (COPD), Rheumatic disease, Mucoid impaction or lymph node	
Congenital bronchial obstruction	Defective bronchial wall, pulmonary sequestration, ectopic bronchus, tracheoesophageal fistula, Yellow-nail syndrome.	
Inflammatory pneumonitis	Aspiration of gastric contents, inhalation of toxic gases	
Excessive immune response	Allergic bronchopulmonary aspergillosis, lung transplant rejection, chronic graft versus host disease	
Abnormal mucous clearance Ciliary defects of airway mucosa, cystic fibrosis, Young's syndrome		
Lung Fibrosis Pulmonaryfibrosis, pneumoconiosis, Cryptogenic fibrosingalveolitis, sarcoidosis		
Deficient immune response IgG deficiency, IgA deficiency, Leukocyte dysfunction, human immunodeficiency		
Miscellaneous disorders	Yellow nail syndrome, α1 antiproteinase deficiency, Mercury poisoning, Inflammatory bowel disease, Connective tissue disease, Chronic rejection following organ transplantation	

3. Atypical Cystic Fibrosis and the Primary Care Physician

The increasing number of atypical CF, which represents approximately 2% of affected patients [2], will make clinical diagnosis more challenging. Patients who are first diagnosed with CF as adults are more likely to have atypical features such as normal or intermediate sweat chloride results, one organ system involvement, milder lung disease, and/or little or no gastrointestinal disease [8]. Isolated pulmonary dysfunction with bronchiectasis is quite common among these patients. Table 1, summarized the possible etiological factors associated with bronchiectasis [9].

The presence of bronchiectasis with abnormal transport of chloride and sodium across the respiratory epithelium, resulting in thickened, viscous airway secretions will eventually lead to the development of chronic infection of the respiratory tract with a characteristic array of bacterial flora. The chronic infection with Staphylococcus aureus and non-capsulate Haemophilusinfluenzaeoften occur early in the course of this disease, followed by Pseudomanas aeruginosa and Burkholderia cepacia, and much later Stenotrophomonasmaltophilia [10], Alcaligenes xylosoxidans, non-tuberculous mycobacteria [11]. Persistence of these organism in cystic fibrosis has been attributed to some factors as shown in table 2 [12].

Table 2. Factorspromoting bacterial persistence and damage in the CF lung

IMPAIRED CLEARANCE

Viscid mucus	Impaired mucociliary escalator
Altered composition of airways surface liquid	Poor microbial killing by β-defensins and cathelicidin
Increased expression of wrong receptor	Tetrasaccharide of asialoganglioside is receptor for <i>Ps. aeruginosa</i>
Decreased expression of correct receptor	CFTR is receptor for <i>Ps. aeruginosa</i> and binding leads to internalization then epithelial cell plus bacteria desquamated
DAMAGE	
Excessive neutrophil recruitment	Enhanced release of IL-8
Excessive neutrophil activation	Altered intraneutrophil pH regulation
Excessive release of neutrophil products	
Oxidative	Myeloperoxidase leading to protein oxidation
Non-oxidative	Elastase and other proteases leading to proteinase-anti proteinase imbalance
Malnutrition	Down-regulation of anti-inflammatory cytokine IL-10
Bacterial factors and products	Greatly augment damage

Patients with intron 5 allele mutation as in our patient have been shown to manifest mild to moderate pulmonary dysfunction [13], however, this mutation can cause pancreatic insufficiency, although less commonly [14] and their sweat chloride levels varies from normal to elevated, confounding the use of sweat chloride levels as the pathognomonic feature of CF [13]. The presence of chronic cough with cystic fibrosis associated bacteria should raise the suspicion for CF. Also of note is the prevalence of Allergic bronchopulmonary Aspergillosis (ABPA) in patients with CF, as it occurs in up to 15% of patients with this disease [14]. The presence of ABPA with other features highly suggestive of CF should prompt further evaluation. Additionally, any combination of male infertility, unexplained pancreatitis, or recurrent nasal polyps, particularly in the setting of bilateral bronchiectasis, should immediately lead to further evaluation for cystic fibrosis [1, 15, 16]. In the right clinical setting, the confirmation of CF is by identification of CF mutation and positive sweat chloride test. However, atypical CF has lower frequency of delta F508 mutations and higher frequency of unusual CFTR mutations as in our patient [17]. At present, more than 1500 CFTR mutations have been identified, but most of these are not associated with the disease [2, 17]. Twenty-three genes have been identified as conferring substantial dysfunction to produce CF, and 2 of these are identifiable in about 85% of those with the disorder [2, 17]. This means that genetic analysis might not provide a definitive diagnosis in approximately 15% of patients with CF [2]. Studies have also shown that in the United States it is difficult to identify CF mutations that are population-specific, which may be due to ethnic diversity, racial admixture, and the wide range of genetic profiles [18, 19]. With advances in screening and diagnostic techniques, the clinical spectrum of CF has widened with respect to age at presentation, ethnic

background, severity of disease, and extent of organ involvement. Our patient's CF exhibits two of these characteristics and thus provides an opportunity for addressing the need to expand diagnostic and assessment approaches to this disease.

4. Conclusions

Atypical Cystic fibrosis is an uncommon differential diagnosis in primary care settings and can present as one organ system involvement, mild lung disease, and/or little or no gastrointestinal disease. Prompt identification of atypical cases can substantially improve quality of life and life expectancy in these patients. Screening of family members of individuals who have been diagnosed, including possible prenatal testing should also be offered.

REFERENCES

- [1] Boyle MP. Adult Cystic Fibrosis. JAMA. 2007; 298(15):1787-1793.
- [2] ScharamCA. Atypical cystic fibrosis Identification in the primary care setting. Can Fam Physician, 58 (2012), pp. 1341–1345,
- [3] Ward S, Heyneman L, Lee MJ, et al. Accuracy of CT in the diagnosis of allergic bronchopulmonary aspergillosis in asthmatic patients. AJR Am J Roentgenol 1999; 173:937.
- [4] Ratjen F, Döring G. Cystic fibrosis. Lancet 2003; 361:681.
- [5] Katkin, J.P. (2014). Cystic fibrosis: Clinical manifestations of pulmonary disease. In G.B. Mallaroy (Ed.), UpToDate. Retrieved from http://www.uptodate.com/home/index.html.
- [6] Rowe SM, Miller S, Sorscher EJ. Cystic fibrosis. N Engl J

Med 2005; 352:1992.

- [7] Gibson RL, Burns JL, Ramsey BW. Pathophysiology and management of pulmonary infections in cystic fibrosis. Am J RespirCrit Care Med 2003; 168:918.
- [8] Keating CL, Liu X, Dimango EA, Classic respiration disease but atypical diagnostic testing distinguishes adult presentation of cystic fibrosis. Chest 2010;137:1157.
- [9] Hacken NHT, Wijkstra PJ, Kerstjens HAM. Treatment of bronchiectasis in adults. BMJ□: British Medical Journal. 2007;335(7629):1089-1093.
- [10] Valdezarte S, Vindell A, Laiz L et al. Persistence and variability of Stenotrophomonasmaltophilia in cystic fibrosis patients in Madrid, 1991–1995. Emerg Infect Dis 2001; 7: 113–22.
- [11] Pitulle C, Citron DM, Bochner B, et al. Novel bacterium isolated from a lung transplant patient with cystic fibrosis. J Clin Microbiol 1999; 37: 3851–5.
- [12] Hart CA, Winstanley C. Persistent and aggressive bacteria in the lungs of cystic fibrosis children. British Medical Bulletin 2002;61: 81–96.
- [13] Lyczak JB, Cannon CL, Pier GB. Lung Infections Associated with Cystic Fibrosis. Clin Microbiol Rev. 2002 Apr; 15(2):

194-222.

- [14] Kerem, BJ., Rommens JA., Buchanan D., et al. Identification of the cystic fibrosis gene: genetic analysis. Science 1989,245:1073-1080
- [15] Stevens DA, Moss RB, Kurup VP, et al. Allergic bronchopulmonary aspergillosis in cystic fibrosis--state of the art: Cystic Fibrosis Foundation Consensus Conference. Clin Infect Dis. 2003;37Suppl 3:S225.
- [16] Cuppens H, Cassiman JJ. CFTR mutations and polymorphisms in male infertility. Int J Androl. 2004;27(5):251-256.
- [17] Cohn JA, Friedman KJ, Noone PG, et al. Relation between mutations of the cystic fibrosis gene and idiopathic pancreatitis. N Engl J Med. 1998;339(10):653-658.
- [18] Fierbinteanu-Braticevici C, Hodina AC, Oprea G, Jinga M (2014) Case Report on a 21 Years Old Female Patient with Acute Pancreatitis in Cystic Fibrosis. Gastroenterol Pancreatol Liver Disorder 1(1): 1-3.
- [19] Farrell PM, Rosenstein BJ, White TB, Accurso FJ, Castellani C, Cutting GR, et al. Guidelines for diagnosis of cystic fibrosis in newborns through older adults: Cystic Fibrosis Foundation consensus report. J Pediatr. 2008;153(2):S4–14.