

Rare Anatomical Variations of Nasal Turbinates: A Prospective Study

**Borligegowda Viswanatha^{*}, Suprabha Munnur Haridas, Maliyappanahalli Siddappa Vijayashree,
Abhilasha Somshekhar, Praveena Vemanna**

Otorhinolaryngology Department, Bangalore Medical College & Research Institute, Bangalore, India

Abstract With the advent of nasal endoscopes and CT scans, many anatomical variations of nasal turbinates have been described. The most commonly described variation is middle turbinate pneumatization (concha bullosa). Paradoxical middle turbinate is another rarely encountered anomaly. Superior and inferior turbinate pneumatizations have also been described. Rare turbinate anomalies that resemble the middle turbinate are described in recent years. They are - accessory middle turbinate, secondary middle turbinate and bifid inferior turbinate. In the present study 900 patients with sinonasal disease who underwent nasal endoscopy, were evaluated for rare anatomical nasal turbinate variations - accessory middle turbinate, secondary middle turbinate and bifid inferior turbinate. In this study there were 6 patients with accessory middle turbinate, 2 patients with secondary middle turbinate and one patient with bifid inferior turbinate.

Keywords Anatomical variations, Nasal turbinates

1. Introduction

The embryological development of the nasal turbinate is a complex process. During this development anatomic variations may occur at multiple points [1]. The nasal turbinates extend from the lateral nasal wall into the nasal cavity. The middle turbinate originates from the second ethmoturbinate and the inferior turbinate develops from the maxilloturbinate. The uncinate process takes its origin from the first ethmoturbinate. The supreme, superior and middle turbinates are parts of the ethmoid bone. The inferior turbinates are a pair of independent bones [2, 3].

Different anatomic variations of the middle turbinate have been reported. They are concha bullosa, the paradoxically bent middle turbinate, secondary middle turbinate, accessory turbinate, duplicate turbinate and sagittally clefted middle turbinate [1, 4-7]. These variations are important because they can predispose to the inflammatory pathologies. Middle turbinate is used as an important landmark in endoscopic sinus surgery. Awareness of anatomical variations of turbinates and its clinical importance are important for otorhinolaryngologist. They are useful in evaluation of patients with nose and paranasal sinus diseases and to avoid complications during endoscopic sinonasal surgery [1].

In the present study 900 patients with sinonasal disease who underwent nasal endoscopy, were evaluated for rare

anatomical nasal turbinate variations - accessory middle turbinate, secondary middle turbinate and bifid inferior turbinate.

2. Aim of the Study

To study the rare anomalies of the nasal turbinates:

1. Accessory middle turbinate,
2. Secondary middle turbinate and
3. Bifid inferior turbinate.

3. Materials and Methods

In this study 900 patients with various sinonasal complaints, undergoing diagnostic nasal endoscopy were evaluated for rare turbinate anomalies. There were 6 patients with accessory middle turbinate, 2 patients with secondary middle turbinate and one patient with bifid inferior turbinate.

1. Accessory middle turbinate:

In this study there were 6 patients with accessory middle turbinate. They went through diagnostic nasal endoscopy for their nasal complaints. Four patients were male and two patients were female. Four patients had deviated nasal septum, one patient had epistaxis and one patient had allergic rhinitis. All the patients underwent required treatment. Accessory middle turbinate was unilateral in five cases and bilateral in one case. In all the 6 patients accessory middle turbinates were asymptomatic.

* Corresponding author:

drbviswanatha@yahoo.co.in (Borligegowda Viswanatha)

Published online at <http://journal.sapub.org/otolaryn>

Copyright © 2017 Scientific & Academic Publishing. All Rights Reserved

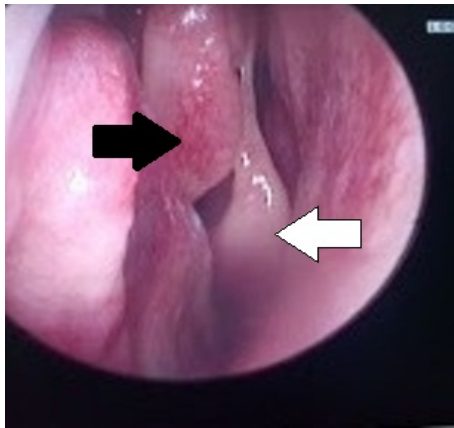

Figure 1. Endoscopic picture showing accessory middle turbinate [black arrow] and middle turbinate [white arrow] on the right nasal cavity

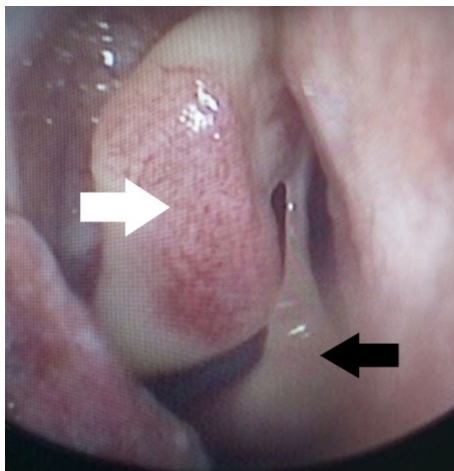

Figure 2. Endoscopic picture showing accessory middle turbinate [black arrow] and middle turbinate [white arrow] on the right nasal cavity

2. Secondary middle turbinate:

In this study 2 patients had secondary middle turbinate. Two patients were female. One patient had allergic rhinitis and nasal endoscopy was done for the complaints of bilateral nasal obstruction [Figure 3]. She was treated for allergic rhinitis.

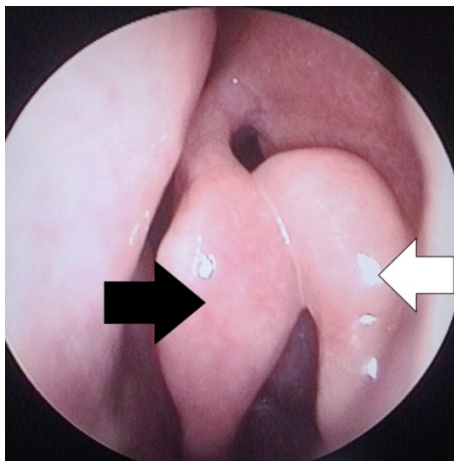

Figure 3. Endoscopic view of the middle turbinates [white arrow] showing the secondary middle turbinate [black arrow]

Second patient presented with unilateral nasal obstruction on the left side. Diagnostic nasal endoscopy showed an antrochoanal polyp and secondary middle turbinate on the left side [Figure 4].

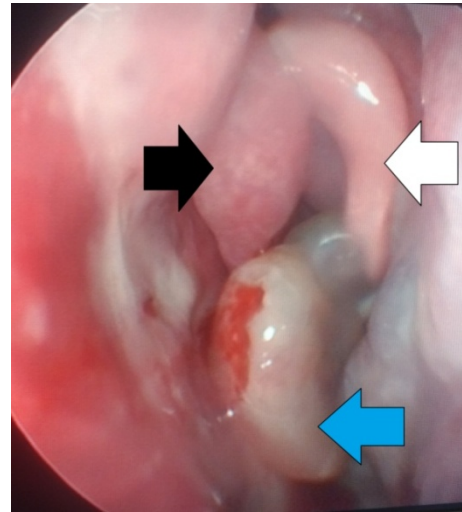

Figure 4. Endoscopic view of the middle turbinates [white arrow] showing the secondary middle turbinate [black arrow] and antrochoanal polyp [blue arrow]

Coronal CT scans of nose and paranasal sinuses showing the left secondary middle turbinate and soft tissue mass arising from infero-lateral wall of the left maxillary sinus. It was coming out of the ostium into the nasal cavity.

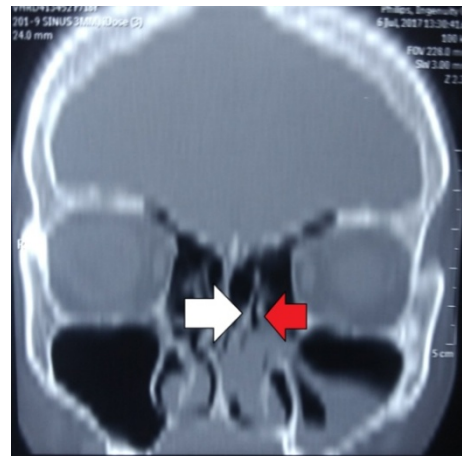

Figure 5. Coronal CT scan of the paranasal sinuses showing the left middle turbinate [white arrow], secondary middle turbinate [red arrow] and soft tissue mass in the left maxillary antrum and nasal cavity

Axial computed tomography scans of the paranasal sinuses showed a soft tissue mass arising from the lateral wall [Figure 6]. It was interesting to note that the soft tissue mass had come out of the antrum before completely filling the nasal cavity. Usually antrochoanal polyps partially or completely fill the antrum before it comes into the nasal cavity through the ostium.

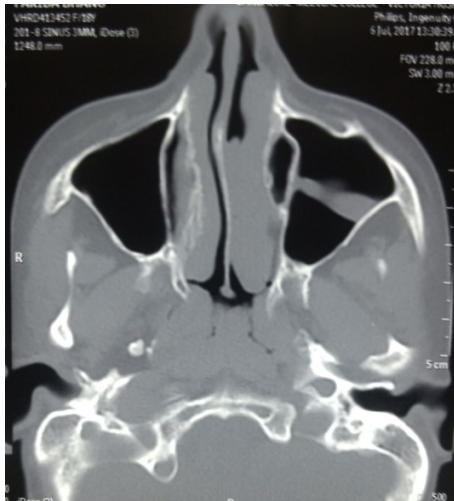

Figure 6. Axial computed tomography scan of the paranasal sinuses showing the soft tissue mass in the left maxillary antrum and nasal cavity

Patient underwent endoscopic assisted polypectomy under general anaesthesia and polyp was sent for histopathological examination. Histopathological examination show the picture of an inflammatory polyp.

3. Bifid inferior turbinate:

In this study one patient had bifid inferior turbinate. This patient presented with headache and left nasal discharge of one month duration. Nasal examination showed discharge in the left middle meatus. Diagnostic nasal endoscopy showed discharge in the left middle meatus. On the right side a turbinate like mass was seen in the right middle meatus [Figure 7].

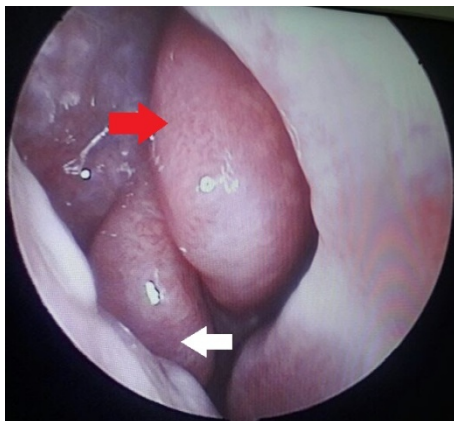

Figure 7. Endoscopic view showing the bifid inferior turbinate [white arrow] and middle turbinate [red arrow] on the right side

Patient was treated with a course of antibiotic as per the pus culture and sensitivity report. Patient was symptom free at the end of two weeks. To confirm the endoscopy findings on the right side CT scan of nose and paranasal sinuses was done.

Coronal CT scans of the paranasal sinuses showed a right bifid inferior turbinate and uncinat process of that side was absent on the right side. Since it was asymptomatic no surgical intervention was done.

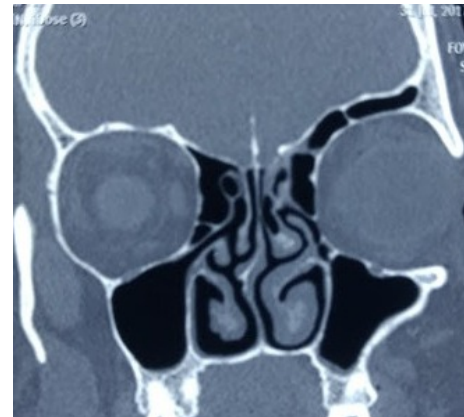

Figure 8. Coronal CT scans of the paranasal sinuses showed a right bifid inferior turbinate and uncinat process of that side is absent

4. Discussion

Turbinate anomalies that can mimic middle turbinate are the accessory middle turbinate, secondary middle turbinate and bifid inferior turbinate [8, 9].

Accessory middle turbinate has been described as a medially bent and an anteriorly folded uncinat process [8, 9]. It can resemble a secondary middle turbinate or bifid inferior turbinate. It is different from the secondary middle turbinate because of its distinct developmental origin [9, 10]. Accessory middle turbinate is a variation formed by displacement of the uncinat process medially [10]. In a study by Murat Ozcan et al the incidence of accessory middle turbinate was found to be 6.8% [10].

According to Bae S and Lim S [8], if the normal uncinat process is present in a patient with a doubled middle turbinate, the term *accessory middle turbinate* is appropriate. In contrast, if a turbinate like structure originates from the inferior turbinate and the uncinat process is absent, the term *bifid inferior turbinate* is appropriate.

Accessory middle turbinate may appears as an additional middle turbinate during endoscopic examination. Murat Ozcan [10] suggests that during surgical interventions of ostiomeatal unit, frontoethmoid recess or nasolacrimal duct, an accessory middle turbinate that resembles real middle turbinate should be differentiated and correct anatomic orientation should be maintained [10].

In the present study there were six cases of accessory middle turbinate. Four cases had bilateral accessory middle turbinate and two cases had unilateral accessory middle turbinate. They were detected during nasal endoscopic examination for other sinonasal symptoms.

The secondary middle turbinate is a rare anatomical nasal cavity variation that was first described by Khanobthamchai et al. [11]. It consists of bone covered by soft tissue and originates from the lateral wall of the middle meatus [5, 11, 12]. The secondary middle turbinate, a bony projection that arises from the lateral nasal wall, is a rare variation, differing from the accessory middle turbinate by its distinct

developmental origin [9]. It originates from the lateral nasal wall just beneath the basal lamella [12]. The incidence has been reported to be 1.5% by Khanobthamchai *et al* [11], 6.8% by Aykut *et al* [13] and 0.8% by Aksungur *et al* [4]. Khanobthamchai *et al* defined the secondary middle turbinate as an incomplete anterior wall of the ethmoid bulla without explaining its club-like tip [11]. Aksungur *et al* suggested that secondary middle turbinate might be an additional turbinate originating embryologically from a section of a frontal ridge [4]. The secondary middle turbinate can be mistaken for a polyp or an osteoma at endoscopic examination [5].

The secondary middle turbinate projects from the lateral nasal wall in the middle meatus, and traverses medially and superiorly [11]. Aksungur *et al.* [4] and Apaydın *et al.* [5] reported cases with secondary middle turbinate, which curve inferiorly and medially. According to Apaydın *et al.*, superomedially projected secondary middle turbinate has no clinical significance. However, inferiorly projected secondary middle turbinate, especially if hypertrophied and pneumatized, may narrow the ostiomeatal unit and predispose to inflammatory sinus disease [1, 5, 12]. In the present study one patient had had inflammatory antrochoanal polyp on the same side. It was interesting to note that the soft tissue mass had come out of the antrum before completely filling the nasal cavity. Usually antrochoanal polyps partially or completely fill the antrum before it comes into the nasal cavity through the ostium. This may be due to altered physiology of the air flow in the nasal cavity caused by the secondary middle turbinate.

The secondary middle turbinate was reported to be bilateral in all cases in the literature [4, 5, 11]. Aksungur *et al* examined coronal computed tomographies of 253 cases of sinusitis for the presence of additional turbinates and bilateral secondary middle turbinates were detected in two cases [4]. Adil Ozturk reported first case of unilateral inferolaterally projecting secondary middle turbinate [1]. In the present study both the cases had unilateral secondary middle turbinate.

Bifid inferior turbinate was described for the first time by Aksungur *et al* [4] in 1999. It is an extremely rare anatomical variation that arises during embryological development of the lateral nasal wall. There will be two turbinates in place of the single, inferior turbinate. It is diagnosed by paranasal sinus CT and endoscopic nasal examination [3].

The first case described by Aksungur *et al* [4] had a unilateral bifid inferior turbinate and bilateral secondary middle turbinates; the uncinate process on the side of the bifid inferior turbinate was absent. Another case reported by Spear *et al* had bilateral bifid inferior turbinates and did not have any variations of the middle turbinate. The uncinate processes were absent bilaterally [7]. Seluck published report of bilateral bifid inferior turbinates coexisting with a unilateral secondary middle turbinate. [3]. Murat ozcan *et al* evaluated nose and paranasal sinus CT scans of 384 patients and found one case of bilateral bifid inferior turbinate [10]. In the present study patient had an unilateral bifid turbinate.

To the best of our knowledge ours is 5th reported case of bilateral bifid inferior turbinate.

According to Murat *et al* [10] none of the turbinate variations have significant association with mucosal pathologies. They are of the opinion that during endoscopic sinus surgery, whether variation of the turbinates need surgical intervention or not is important for choosing the appropriate treatment approach.

5. Conclusions

The uncommon anatomical variations of nasal turbinates are accessory middle turbinate, secondary middle turbinate and bifid inferior turbinate. Nasal endoscopic examination and CT scans can easily identify such uncommon anatomical variations. These variations may not be clinically significant. None of the turbinate variations have significant association with mucosal pathologies. The knowledge of anatomical anomalies of turbinates is important in evaluating patients with nasal and paranasal sinus diseases. In symptomatic patients, surgeon should be aware of these variations to avoid any complications during surgery.

REFERENCES

- [1] Ozturk A, Alatas N, Ebru Ozturk E, Ziylan SZ. First secondary middle turbinate. *European Journal of Radiology Extra* 2004; 52:93 – 95.
- [2] Stammberger H. *Functional Endoscopic Sinus Surgery*. Philadelphia: Mosby Year Book, 1991; 49-87, 145-268.
- [3] Seluck A, Ozcan KM, Ozcan I, Dere H. Bifid inferior turbinate: a case report. *The Journal of Laryngology & Otology* 2008;122:647-649.
- [4] Aksungur EH, Bıçakçı K, İnal M, *et al.* CT demonstration of accessory nasal turbinates: secondary middle turbinate and bifid inferior turbinate. *Eur J Radiol* 1999; 31:174-176.
- [5] Apaydın FD, Duce MN, Yıldız A, Eğilmez H, Ozer C, Talas D. Inferomedially projecting pneumatized secondary middle turbinate. *Eur J Radiol* 2002;43:42-44.
- [6] Rossiter JL. Sagittally-clefted middle turbinate: an endoscopic view. *Ear Nose Throat J* 1995; 74:452.
- [7] Spear AS, Brietzke SE, Winslow MJ. Imaging case study of the month bilateral bifid inferior turbinates. *Ann Otol Rhinol Laryngol* 2003; 112:195-196.
- [8] Bae S, Lim S. Accessory middle turbinate. *Otolaryngology–Head and Neck Surgery* 2010; 142:770-771
- [9] Lin Y, Lin YS, Su WF, *et al.* A secondary middle turbinate co-existing with an accessory middle turbinate: an unusual combination of two anatomic variations. *Acta Otolaryngol* 2006; 126:429- 431.
- [10] Murat Ozcan K, Selcuk A, Ozcan I, Akdogan O, Dere H. Anatomical variations of nasal turbinates. *The journal of craniofacial surgery* 2008;19:1678-1682.

- [11] Khanobthamchai K, Shankar L, Hawke M, Bingham B. The secondary middle turbinate. *J Otolaryngol* 1991; 20:412- 413.
- [12] Jeong. Choi JH. Frontal sinusitis caused by first and second secondary middle turbinates co-existing with an accessory middle turbinate. *Jpn J Radiol* 2013; 31:352-356.
- [13] Aykut M, Gümüşburun E, Müderris S, Adigüzel E. The secondary nasal middle concha. *Surg Radiol Anat* 1994; 16:307-309.