

Trigeminal Neuralgia- Review of Literature

Rajani Singh

Department of Anatomy, UPUMS Saifai Etawah, India

Abstract Trigeminal Neuralgia is a syndrome consisting of excruciating and lancinating facial pain. It is dreaded diseases and cripples a person so much that it is given a name “suicide disease.” This condition may lead to anxiety and depression in patients due to apprehension. Literature search has been carried out between September-December 2019 using various data bases and terms related to trigeminal neuralgia in the Department of Anatomy UPUMS Saifai Etawah India. It is said that focal demyelination at the trigeminal root entry zone is the underlying cause of this condition. According to many authors vascular compression of the nerve root causes this demyelination in most patients. To alleviate severe pain associated with this disorder, non-steroidal anti-inflammatory agents, narcotics or oral steroids may be administered. In refractory cases surgical manipulations like microvascular decompression of the trigeminal nerve or Gamma knife therapy may ameliorate symptoms. Considering severity of the condition and its immense clinical implications, review has been carried out to consolidate and update the existing knowledge and to elucidate common pitfalls in management of this disorder.

Keywords Trigeminal neuralgia, Demyelination, Vascular compression

1. Introduction

Trigeminal Neuralgia (TN) also known as tic douloureux is an important illness. Its significance increases as it cripples a person so much and causes suffering to such an extent that it is sometimes referred to as the “suicide disease.” It is one of the most painful conditions and can result in depression. Incidence of TN is approximately 4.5 cases per 100,000. Its frequency increases with advancing age and is more prevalent in women than in men in the ratio of 2:1 [1]. The TN can be treated effectively with medications but in refractory cases, invasive procedures are adopted. Here, a review of its history, clinical complications, causatives and common pitfalls in the diagnosis and management of TN has been performed. Considering the severity of diseases, updating and consolidating the related knowledge is essential. Therefore review study has been carried out. The study will be of paramount importance to neurologists and neurosurgeons in diagnosis and treatment of this neurological disorder.

2. Material and Methods

Literature was explored in the department of Anatomy, UPUMS saifai during September 2019- Dec. 2019 using the following data bases: Medline, pubmed, Willy online library, research Gate, Scielo, Scopmed, Web of Science and Amed.

Papers containing original data were selected and secondary references retrieved from bibliographies.

Only English language articles and selected reference text books were taken into account for search. Terms used for literature search were as appended below: anatomy of trigeminal nerve, trigeminal neuralgia, trigeminal neuralgia and its clinical significance.

3. Clinical Features

Trigeminal neuralgia is of two main types: typical and atypical trigeminal neuralgia. Both forms may occur in the same person.

It was John Fothergill who firstly elucidated trigeminal neuralgia in 1773 and presented his work entitled “On a Painful Affliction of the Face.” in the Medical Society of London [2,3] and these patients of John Fothergill with trigeminal neuralgia were treated surgically by John Murray Carnochan. Both these stalwarts were graduates of the University of Edinburgh Medical School [4]. Fothergill described trigeminal neuralgia in 14 patients. According to him pain of trigeminal neuralgia was sudden, sharp, excruciating, of short duration and triggered by light touch or eating. Some authors report the pain of trigeminal neuralgia as electric, lancinating with an abrupt onset and termination, remaining for few seconds and can be so intense that the patient often winces in a tic-like fashion [4]. The pain of trigeminal neuralgia is confined to the area of distribution of the trigeminal nerve. Cutaneous stimuli within specific “trigger zones” may induce pain. Pain is so severe that patients unable to chew, drink, shave or brush their teeth. Rarely the site of pain is remote to the site of stimulation.

* Corresponding author:

nani_sahayal@rediffmail.com (Rajani Singh)

Received: Oct. 11, 2020; Accepted: Nov. 9, 2020; Published: Nov. 28, 2020

Published online at <http://journal.sapub.org/mmedicine>

Some patients will have a brief refractory period following an attack, during which subsequent cutaneous stimuli will not trigger an episode [5]. So, some patients may invoke an attack so that they can carry out essential activities like brushing the teeth, shaving etc.

Sometimes, cross-modal stimuli such as a bright light or loud noise elicit an attack. Occasionally the pain starts spontaneously without any stimulation. It disturbs the lifestyle as tasks like eating, shaving and brushing may set off the pain of TN. The pain may be exasperated by wind, chewing and talking. The pain occurs in cycles with remissions lasting months or even years [6].

Pain of TN varies during day and may be aggravated in morning which may be due to waning effect of medicine or increased facial stimulation associated with increased morning activities. Pain attacks are characteristically absent during sleep. Pain usually occurs in spells and may remain for weeks to months. Pain of TN is so severe and disabling that during the period of remission the patient is worried as to when the patient will get the next attack and how severe it will be and may lead to depression and anxiety [7,8]. Between attacks, there is often anxiety regarding the subsequent attack [7]. During attack free period, there is no symptom except hypoesthesia [7]. Both sides of face are reported to be affected in 1-6% cases. But both sides of face are less likely to be affected at the same time [6]. If both sides of face are involved at the same time it suggests that pathology lies in both trigeminal nerves since each side of face is innervated by only one trigeminal nerve. Pain attacks may increase in frequency and severity with passage of time. Slowly other branches of TN may be afflicted.

If both sides of face are involved or other cranial nerves are affected simultaneously like V and VII nerve or V and IX nerve, it suggest systemic cause which may include multiple sclerosis or spanning cranial tumors [8]. Above mentioned features are suggestive of Type I TN. There is another type of TN in some patients described as A typical trigeminal neuralgia which is briefed below.

4. Atypical Trigeminal Neuralgia

The atypical form of the disorder known as Trigeminal Neuralgia Type 2 (TN-2), is characterized by a constant aching, burning and stabbing pain of somewhat lower intensity when compared to Type 1. Pain of this type of TN is constant in 50% of patients whereas that of Type I is sharp and fleeting in nature. Both forms of pain may occur in the same person, sometimes at the same time [9].

TN-2 is supposed to be caused by a compression affecting delayed pain carrying nerve fibers rather fast pain fibers or have long-term, chronic injury anywhere along the nerve's course [9].

5. Anatomy of Trigeminal Nerve

The trigeminal nerve is a paired Vth cranial nerve which

emerges on the anterior surface of the pons (Fig. 1). The trigeminal nerve arises from one motor nucleus and three sensory nuclei in the brainstem. It consists of sensory and motor roots. The roots pass anteriorly through the prepontine cistern and Meckel's cave to the trigeminal ganglion in the middle fossa. The three branches, the ophthalmic nerve (V₁), the maxillary nerve (V₂), and the mandibular nerve (V₃) emanate from the trigeminal ganglion [Fig. 1].

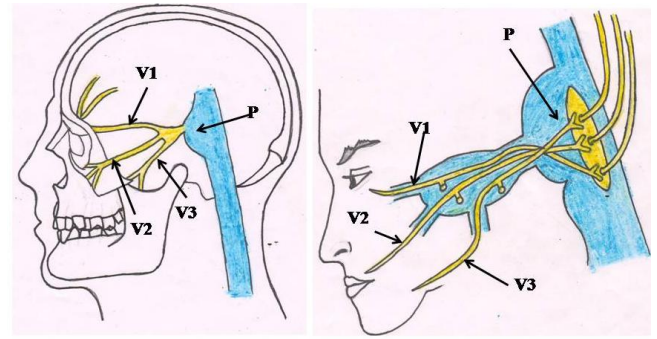

Figure 1. Attachment of trigeminal nerve to pons and its three branches Ophthalmic (V₁), Maxillary (V₂) and Mandibular (V₃) nerves. P= pons

The ophthalmic nerve (V₁) is the smallest of the three divisions of the trigeminal nerve. It passes forward in the lower part of the lateral wall of the cavernous sinus to reach the superior orbital fissure. The ophthalmic branch controls eye, upper eyelid, and forehead. The maxillary nerve (V₂), the intermediate division of the trigeminal nerve, is purely sensory in function. The V₃, which is the largest division of the trigeminal nerve, is made up of two roots: a large, sensory root, which proceeds from the lateral part of the trigeminal ganglion and emerges almost immediately through the foramen ovale of the sphenoid bone and a small motor root arising around the superomedial part of the main sensory root in the pons that passes below the trigeminal ganglion and unites with the sensory root just outside the foramen ovale. The maxillary branch regulates lower eyelid, cheek, nostril, upper lip, and upper gum while the mandibular branch controls jaw, lower lip, lower gum, and some muscles of mastication. One, two, or all three branches of the nerve may be implicated in this disorder. Trigeminal neuralgia most commonly involves the maxillary nerve or V₂ and mandibular nerve or V₃ of the trigeminal nerve and less commonly the combinations of V₁/V₂, V₂/V₃, or all 3 divisions [10]. The ophthalmic nerve is solely involved in less than 5% of patients [1,10]. If V₁ and V₃ are afflicted without involving V₂ than diagnosis of TN is doubtful. Trigeminal nerve besides other structures innervates the skin of face through its three branches, V₁, V₂ and V₃ [Fig. 2].

With the progress of disease the refractory period between attacks gradually diminish and may ultimately vanish because of waning efficacy of medications. As the disease duration increases other branches of TN may be affected as is clear from a study done by Barker 1996. In this study, patients with pain along the distribution of V₁, V₂ and V₃ had mean diseases duration was of 6.8, 7.2 and 8.7 years respectively [10]. Ultimately few patients may feel pain

between typical attacks which is described as atypical trigeminal neuralgia.

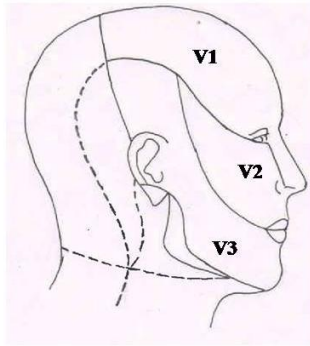

Figure 2. Showing area of face innervated by three branches of trigeminal nerve, Ophthalmic (V1), Maxillary (V2) and Mandibular (V3) nerves

Patient burden from TN is considerable as evident from cross-sectional study carried out [11]. Even after suitable treatment about 15% of patients expressed that the pain was severe and additional 50% as moderate. In addition to this, there is notable association between different daily task, mood, work and social relationships [11]. Prolonged and severe attacks of pain may culminate into inadequate nutrition, hydration and dental care [4].

6. Pathogenesis

In 1829, Charles Bell studied the functions of the trigeminal and facial nerves and advocated that paroxysmal pain in trigeminal neuralgia is due to dysfunction of the trigeminal nerve [12].

The etiology of TN is unclear but may be due to loss of myelin sheath surrounding the trigeminal nerve [13]. According to Hamlyn in 80-90% cases, TN is caused by compression of trigeminal nerve by overlying vessel [14].

Certain authors suggest demyelination may be due to compression and throbbing effect of enlarged or an aberrant branch of superior cerebellar artery against the microvasculature of the trigeminal nerve as it exits from the pons [15]. Compression is caused by superior cerebellar artery in 75% and anterior inferior cerebellar artery in 10% cases of TN [16]. Besides, a vein is found to compress the nerve in about 68% of cases [10].

Continuous compression of trigeminal nerve may damage the myelin sheath resulting in erratic, aberrant and hyperactive functioning of the nerve causing pain at the slightest stimulation in the area innervated by the nerve as after demyelination the pain signals do not stop after the stimulation is over. Mechanical displacement caused by compressing vessel generates aberrant impulses in demyelinated axons [17] and ectopic spontaneous nerve and abnormal nonsynaptic impulses [18].

Demyelination may also be caused by aneurysm, by an arteriovenous malformation [19], by a tumor such as an arachnoid cyst or meningioma in the cerebellopontine angle

[20] or by a traumatic event, multiple sclerosis and stroke. TN is observed in 3-4% of patients with multiple sclerosis [20]. A tumor may compress against the trigeminal nerve causing TN. This is a rare cause. Physical damage to the nerve may be due to injury like facial trauma, a dental or surgical procedure, or infection. There may be family history leading to TN.

If peripheral compression of nerve occurs for brief period, it usually does not cause pain. Continuous compression culminates in local demyelination with no loss of axon potential continuity but subsequently may lead to axonal degeneration. According to some authors trigeminal neuralgia is caused by demyelination of axons in the Gasserian ganglion, the dorsal root or both [20]. Few authors believe that idiopathic trigeminal neuralgia is due to demyelination of trigeminal sensory fibers within the proximal nerve root [17].

Since the fibers are arranged in multiple layers in Trigeminal nerve root, its medial compression may lead to V2 symptoms, lateral V3 symptoms and cranial compression V1 symptoms. Focal demyelination in Trigeminal nerve has been demonstrated histologically near vascular indentation in patients with TN due to vascular compression [21].

7. Diagnosis

Trigeminal neuralgia is diagnosed based to symptoms typical of this disorder after excluding other causes of pain such as postherpetic neuralgia. Other factors such as age and sex should also be taken into consideration for it is observed more after the age of 50 years though no age is spared. Moreover women are more commonly affected than men. MRI scan may help eliminate other conditions with similar symptoms such as tooth decay, a tumor, or sinusitis. However, an MRI is unlikely to show the exact cause of nerve irritation.

Trigeminal neuralgia patients should be advised MRI to rule out tumour, other mass lesion, demyelination and stroke [22]. Refractory cases of TN may be advised advanced MRI and MR angiography to rule out Trigeminal nerve demyelination caused by compressing vessel [16].

8. Treatment

Considering the severity of pain and disabling caused by TN, immediate relief of pain is very important.

Nonsteroidal anti-inflammatory agents, narcotics or a short course of oral steroids may provide symptomatic relief. But in all cases, daily prophylactic therapy is recommended.

Treatment of TN can be done by medications but in some cases surgery may be indicated.

9. Medical Treatment

Carbamazepine is first-line of treatment and is effective in

nearly 90% of cases [23]. Morning painful exacerbations can be prevented by advising extended release formulation at night. Gabapentin is second line treatment for trigeminal neuralgia with rare serious adverse effects [24]. Moreover it is neither metabolized nor bound to serum protein. So it can be used safely in the elderly patients [24].

In a most recent study Oxcarbamazepine has shown equivalent efficacy to carbamazepine with lower incidence of adverse side effects [23]. Hence it can be used to treat TN.

In some patients, spontaneous remissions occur, so when the patients are asymptomatic weaning of medications can be considered. If symptoms recur doses should be increased to therapeutic level. But it is not always acceptable since some patients are anxious over next attack of pain [4].

10. Surgical Treatment

In patients with intractable pain or intolerable side effects of medicines, invasive procedures may give relief.

In 1967, Peter Jannetta was first to perform microvascular decompression of the nerve in patients with TN [25].

A retrospective study of microvascular decompression of the nerve in patients with TN by Barker showed complete immediate postoperative relief in 82% of patients and partial in 16%. After one year 75% patients were asymptomatic while after 10 years 64% were pain free [10]. Major complications were rare but included death (0.2%), brainstem infarction (0.1%), severe facial numbness (1.6%), severe ipsilateral hearing loss (1.1%), and cerebrospinal fluid leak (1.5%). Intraoperative brainstem evoked responses can reduce the rate of complications [10].

Less invasive percutaneous procedures for the treatment of trigeminal neuralgia include radiofrequency thermo coagulation, retro-gasserian glycerol injections and trigeminal ganglion balloon compression specially in elderly patients and those with comorbidities [26].

All of these procedures permanently lesion the trigeminal ganglion and there is high incidences of facial numbness, dysesthesia and corneal keratitis. Observational studies suggest that thermocoagulation may provide greater pain relief but may cause permanent dysesthesia than glycerol rhizolysis [27]. However, glycerol rhizolysis is effective for 3 or more years and the procedure has to be repeated when symptoms recur [27].

Stereotactic gamma knife radiosurgery is a non invasive, nondestructive therapy for treating the trigeminal root entry zone with a targeted beam of gamma radiation. It was introduced in 1951 by Lars Leksell to treat trigeminal neuralgia. Because of lack of high-quality neuroimaging for targeting, the procedure was not used for several years [28]. However due to advances in MR imaging and limitations of use of destructive treatments has lead to increased interest in this technology. In a study this technique causes dampening of pain in 94% of patients with TN. In addition to this, Gamma knife radiosurgery cause very low rate of trigeminal dysfunction and more suitable for elderly patients or those

with comorbid disease. Finally, repetitive transcranial magnetic stimulation of the contralateral motor cortex is ultra new therapy under consideration for the treatment of several pain disorders, including trigeminal neuralgia. The technique is still under trial. Further studies are recommended for best treatment regimen and long term tolerability of the procedure [29].

The most modern technique to alleviate pain of TN is Pain Stimulator Placement. Here the surgeon places tiny electrodes underneath the skin at the site of the trigeminal nerve. Small impulses are used to disrupt the misfiring signals via these electrodes, preventing the nerve from sending false messages to the brain [9].

11. Conclusions

Trigeminal neuralgia is one of the most painful and disabling condition. The pain is so severe that it is known as suicidal diseases. So proper management of this condition is very essential. In most of patients, cause of this diseases is vascular compression of trigeminal nerve. In majority of patients, pain is relieved by anticonvulsants. In refractory patients newer methods such as microvascular decompression, gamma knife therapy, and percutaneous treatments can alleviate the pain.

REFERENCES

- [1] Katusic S, Beard CM, Bergstralh E, et al. Incidence and clinical features of trigeminal neuralgia, Rochester, Minnesota, 1945–1984. *Ann Neurol.* 27:89–95; 1990.
- [2] Fothergill J. Of a painful affection of the face. *Medical Observations and Inquiries.* 5:129–142; 1773
- [3] Rose FC. Trigeminal Neuralgia. *Arch Neurol.* 56:1163–1164; 1999.
- [4] Prasad S, Galetta S. "Trigeminal neuralgia: historical notes and current concepts". *The neurologist.* 15 (2): 87–94; 2009.
- [5] Kugelberg E, Lindblom U. The mechanism of the pain in trigeminal neuralgia. *J Neurol Neurosurg Psychiatry.* 22:36–43; 1959.
- [6] Raval AB, Salluzzo J, Dvorak T, Price LL, Mignano JE, Wu JK. "Salvage Gamma Knife Radiosurgery after failed management of bilateral trigeminal neuralgia". *Surg Neurol Int.* 5: 160; 2014.
- [7] Zakrzewska JM, Jassim S, Bulman JS. A prospective, longitudinal study on patients with trigeminal neuralgia who underwent radiofrequency thermocoagulation of the Gasserian ganglion. *Pain.* 79:51–58; 1999.
- [8] Smith JG, Elias LA, Yilmaz Z, Barker S, Shah K, Shah S, Renton T. "The psychosocial and affective burden of posttraumatic neuropathy following injuries to the trigeminal nerve". *J Orofac Pain.* 27: 293–303; 2013.
- [9] <https://www.neurosurgesonsofnewjersey.com/trigeminal>

neuralgia type-2. Accessed in Nov. 2019.

- [10] Barker FG II, Jannetta PJ, Bisonette, et al. The long-term outcome of microvascular decompression for trigeminal neuralgia. *N Engl J Med.* 334:1077–1083; 1996.
- [11] Tolle T, Dukes E, Sadosky A. Patient burden of trigeminal neuralgia: results from a cross-sectional survey of health state impairment and treatment patterns in six European countries. *Pain Pract.* 6:153–160; 2006.
- [12] Wilkins RH, Brody IA. Bell's palsy and Bell's phenomenon. *Arch neurol.* 21:661– 662; 1969.
- [13] Mark Obermann. Treatment options in trigeminal neuralgia. *Ther Adv Neurol Disord.* 3(2): 115; 2010.
- [14] Hamlyn PJ, King TT. Neurovascular compression in trigeminal neuralgia: a clinical and anatomic study. *J Neurosurg.* 76:948 –954; 1992.
- [15] Nurmikko T J, Eldridge P R "Trigeminal neuralgia — pathophysiology, diagnosis and current treatment". *Pain.* 87: 165–166; 2009.
- [16] Yoshino N, Akimoto H, Yamada I, et al. Trigeminal neuralgia: evaluation of neuralgic manifestation and site of neurovascular compression with 3D CISS MR imaging and MR angiography. *Radiology.* 228:539 –545; 2003.
- [17] Love S, Coakham HB. Trigeminal neuralgia: pathology and pathogenesis. *Brain.* 124: 2347–2360; 2001.
- [18] da Silva CJ, da Rocha AJ, Mendes MF, et al. Trigeminal involvement in multiple sclerosis: magnetic resonance imaging findings with clinical correlation in a series of patients. *Mult Scler.* 11:282–285; 2005.
- [19] Singh N, Bharatha A, O'Kelly C, Wallace MC, Goldstein W, Willinsky RA, Aviv RI, Symons SP. "Intrinsic arteriovenous malformation of the trigeminal nerve". *Canadian Journal of Neurological Sciences.* 37 (5): 681–683; 2010.
- [20] Foley P, Vesterinen H, Laird B, et al. "Prevalence and natural history of pain in adults with multiple sclerosis: Systematic review and meta-analysis". *Pain.* 154 (5): 632–42; 2013.
- [21] Hilton DA, Love S, Gradidge T, et al. Pathological findings associated with trigeminal neuralgia caused by vascular compression. *Neurosurgery.* 35:299 –303; 1994.
- [22] Eskandar E, Barker FG II, Rabinov JD. Case 21-2006: a 61-year-old man with left-sided facial pain. *N Engl J Med.* 355:183–188; 2006.
- [23] Jorns TP, Zakrzewska JM. Evidence-based approach to the medical management of trigeminal neuralgia. *Br J Neurosurg.* 21:253–261; 2007.
- [24] Wiffen PJ, McQuay HJ, Edwards Je, et al. Gabapentin for acute and chronic pain [review]. *Cochrane Database Syst Rev.* CD005452; 2005.
- [25] Jannetta PJ. Arterial compression of the trigeminal nerve at the pons inpatients with trigeminal neuralgia. *J Neurosurg.* 17:159 –180; 1967.
- [26] Skirving DJ, Dan NG. A 20-year review of percutaneous balloon compression of the trigeminal ganglion. *J Neurosurg.* 94:913–917; 2001.
- [27] Lopez BC, Hamlyn PJ, Zakrzewska JM. Systematic review of ablative neurosurgical techniques for the treatment of trigeminal neuralgia. *Neurosurgery.* 54:973–982; 2004.
- [28] Leksell L. Stereotaxic radiosurgery in trigeminal neuralgia. *Acta Chir Scand.* 137: 311–314; 1971.
- [29] Khedr EM, Kotb H, Kamel NF, et al. Long lasting antalgic effects of daily sessions of repetitive transcranial magnetic stimulation in central and peripheral neuropathic pain. *J Neurol Neurosurg Psychiatry.* 76:833– 838; 2005.